

**X** TURKISH GERMAN  
GYNECOLOGY  
CONGRESS

www.tajev2014.org

April 30<sup>th</sup> - May 4<sup>th</sup>, 2014  
Titanic Deluxe Hotel,  
Belek - Antalya  
Turkey



# Hysterectomy after myomectomy operation on 10 cm. diameter intramural fibroid case

A.Taner USTA M.D , Önder AYDIN M.D,Evren AKMUT M.D ,Erdal KAYA M.D

*Department of Obstetrics and Gynecology*  
**Bagcilar Training and Research Hospital**  
**ISTANBUL**



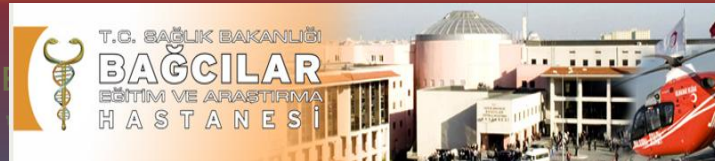

- ❑ 51 years old
- ❑ Parity:
  - Three normal vaginal delivery
- ❑ Myoma was detected while routine gynecologic examination.
- ❑ She didn't have any laboratory abnormality and she hadn't any operation.
- ❑ Transvaginal USG:
  - ❑ 10\*9 cm diameter intramural myoma located at uterin fundus anterior . Endometrial tickness was measured 7 mm diameter. Bilateral ovaries were visually normal sonographic apperance.
- ❑ Patient was insistent about having laparoscopic surgery.
- ❑ Operation was planned.

